Vanishing Twin, Natures Choice

Dr. Saluja J.K.*, Dr. P K Roy**

*Assoc Prof, R.D. Gardi Medical College, Ujjain, **Prof., R.D. Gardi Medical College, Ujjain

Abstract : A surprising finding at emergency Caesarean Section of an empty sac, along with fetus & placenta , was observed. Retrospectively, when USG reports were reviewed it was a case of Vanishing Twin after 20 wks of gestation. This syndrome is diagnosed more frequently since the use of USG has become a common investigation. Probably the twin which vanishes may be chromosomally abnormal. Prognosis of the surviving twin is generally excellent but depends on the etiology of the death of the dead twin. [Saluja J et al NJIRM 2013; 4(5) : 111-113]

Key Words: Vanishing Twin, Papyraceous gestational sac.

Author for correspondence: Dr. Saluja J K, Assoc Prof, R.D. Gardi Medical College, Ujjain,

E-mail : rupamj@yahoo.com

Introduction: Phenomena of Vanishing Twin was first recognized in 1945. Incidence 1 in 12000 cases $(0.008\%)^1$. Occurs when one fetus in multi gestational pregnancy dies in uterus early, and is partially or completely reabsorbed. This syndrome has been diagnosed more frequently since the use of ultrasonography in early pregnancy. A surprising finding at emergency Caesarean Section of an empty sac, along with fetus & placenta, was observed in C.R. Gardi Hospital, Ujjain. Retrospectively, when USG reports were reviewed it was a case of one twin vanished after 20 wks of gestation.

Case Report : A 30 yrs old G5P3 was admitted with history of 9 month amenorrhoea, pain abdomen and watery discharge per vaginum since 1 day. On general examination there was nothing specific except mild oedema feet. Abdominal examination revealed - pregnancy with transverse lie, FHS 140/min, regular. Vaginal Examination – Cervix 2cm dilated, not effaced, membranes absent, foetal fingers felt. Investigations: Hb – 12gms/dl, Blood grouping &Rh typing – A+ve, RBS – 84mg%, Urine - N A D , VDRL – NR, HbSAg – negative, HIV – negative.

Emergency caesarean section was done for premature rupture of membranes with transverse lie. She delivered male child weighing 2.6 kg. Placenta delivered, along with it a yellowish brown 12x10 cm sac containing a tissue mass of 6x3cm. At this juncture twin pregnancy was suspected. Postoperative period was uneventful and patient discharged on 8th day. On enquiring, she gave the reports of previous USG's (table 1). From above third ultrasonography reports it was evident that in second trimester there was discordant growth of twins. The abdomen circumference differ by more than 20mm. Fourth USG showed only one fetus that means second twin vanished and only sac remained after 20 wks.

Figure 1: Placenta , along with yellowish brown 12 x 10 cm sac containing a tissue mass 6 x 3 cm

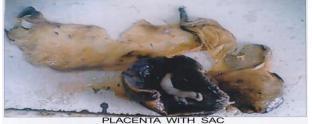

HISTOPATHOLOGY: Placenta with sac showing placental tissue with areas of extensive degeneration. There was a well defined and well delineated plaque of perivillous fibrin deposit which strongly favoured the phenomenon of "vanishing twin". The foci consisted of chorion lined sac filled with amorphous like material surrounded by degenerative chorionic villi.

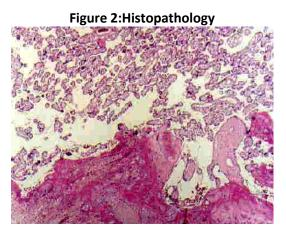

No.	1st Twin	2nd Twin			Diagnosis			
	Biometry	Gestation	Biom	etry	Gestation			
		(Weeks)			(Weeks)			
1	Gestation sac	7 wks 1 day	Gestation sac		7 wks 1 day		Two gestational sac 7 wks 1	
	24.9mm		24.9mm				day	
	no fetal pole		no fetal pole				No fetal pole	
2	CRL 24.9mm	9 wks 1 day	CRL 24.9mm		9 wks 1 day		Twin pregnancy 9wks 1 day with cardiac activity	
3	BPD–46mm	19.6 wks	21mm		13.3 wks		Twin Live Fetus	
	HC-164mm	19.1 wks	93mr	n	14.2 wks		st 1 fetus 19-20 wks	
	AC-147mm	20 wks	76mm 14mm		14 wks		nd	
	FL-30mm	19.2wks			14.1 wks		2 fetus13-14wks	
Only one fetus								
4	BPD- 82.7mm	33 wks 2 days		No comm	o comment on 2nd		Single live fetus with transverse	
	FL – 62.9 mm	32 wks 4 days		fetus in Sonography		lie	lie	
	AC – 279mm	32 wks 0 days	reports		32 v		vks 4 days + 1 wk	
5	BPD- 90.9mm	36 wks 6 days 37 wks 1 day 39 wks 1 day		fetus in Sonography lie		Sing	Single live fetus with transverse	
	FL– 72.4mm					lie		
	AC – 352mm					37 v	37 wks 5 days + 1 wk	
	HC – 330mm	37 wks 4 days						
5	BPD- 90.9mm FL- 72.4mm AC - 352mm	36 wks 6 days 37 wks 1 day 39 wks 1 day		No comment on 2nd fetus in Sonography		Sing lie	le live fetus with	

Table 1: USG Study Fetus

Diagnosis Vanished Twins gestational sac with degenerative placenta with vanishing twin phenomena.

Discussion: Retrospectively when asked, she was given clomiphene tablet. Since the introduction of gonadotrophin in 1959 and clomiphene citrate in 1961 for ovulation induction, a major increase in multifetal pregnancies has occurred². Careful examination of the Placenta revealed histologic evidence of the vanished twin. With the advent of ultrasound, early loss of a member of a multiple gestation has been identified^{3,4} and has been described as "the vanishing twin"5 or the "vanishing twin syndrome"⁶. There is frequent lack of confirmatory histologic evidence in reported vanishing twins⁷. Rate of vanishing twin reported: 71% of twins diagnosed by USG before 10wks⁸. 63% of twins diagnosed by USG between 10-15 wks. 0% whose multiple gestations diagnosed after 15wks of gestations in same series. To confirm diagnosis of vanishing twin ultrasound and histopathology should be co-related.

Conclusion: Clinical outcome of such cases is as per nature's law of survival of the fittest. Probably the

twin which vanishes may be chromosomally abnormal. The left one fetus as it becomes singleton gets best nutrition and grows normally. The cause of transverse lie in this case is difficult to explain.

References:

- 1. Saier F, Burden L, Cavanagh D. Fetus papyraceus: an unusual case with congenital anomaly of the surviving fetus. Obstet Gynecol 1975; 45:217.
- Vikranth U, Borkar N V, Desai S K, Kania P, Rangoonwala N H. A quadruplet pregnancy Obstet Gynecol India 2007; 57: 439 - 41.
- Levi S, Reimers M. Demonstration echographique de la frequence relativement elevee des grossesses multiples humaines pendant la periode embryonnaire. L"implantation de L"oeuf. Paris, Masson, 1978, pp 295-307.
- Varma TR: Ultrasound evidence of early pregnancy failure in patients with multiple conceptions. Br J Obstet Gynaecol 1979; 86:290.
- 5. Jeanty P, Rodesch F, Struyven J: The vanishing twin. J Belge Radiol 1982;63: 526.

- 6. Landy HJ, Deith L, Deith D. The vanishing twin. Acta Genet Med Gemellol (Roma)1982;31:179.
- 7. Sulak LE, Dodson MG: The vanishing twin: pathologic confirmation of an ultrasonographic phenomenon. Obstet Gynecol 1986; 68: 811-15.
- 8. Levi S:Ultrasonic assessment of the high rate of human multiple pregnancy In the first trimester JC U 1976: 84 :22

Conflict of interest: None Funding: None