Evaluation Of Changes In The Oral Environment With Lingual Orthodontic Appliances

Akshay Gupta*, S. Vikram**, Karanprakash Singh ***, Anur Gupta****

* Associate professor & HOD, Department of Orthodontics, Indira Gandhi Government Dental College, Jammu, ** HOD, Department of Orthodontics, Vinayaka Mission's Sankarachariar Dental College, Ariyanoor, SALEM, Tamilnadu, India,

*** MDS, Reader, Department of Public Health Dentistry, Luxmi Bai Institute of Dental Sciences & Hospital, Patiala, **** MDS, Department of Orthodontics, Jammu

Abstracts: <u>Background & Objective</u>: Lingual orthodontics is gaining more popularity in orthodontic centers. The purpose of present study is to evaluate changes in the oral cavity with lingual orthodontic appliances. <u>Methodology:</u> The epidemiological study was conducted among 45 patients with lingual orthodontics. Before the start of orthodontic treatment all the patients received proper oral prophylaxis. The incidence of White Spot Lesions (WSLs), plaque accumulation and gingivitis were evaluated at the interval of one, six and twelve months using WSL index developed by Gorelick et al., (1982), Silness & Löe plaque index and Löe & Silness gingival index respectively. The Student's t test and ANOVA test were used with a significance level of 5%. <u>Results:</u> The frequency of WSLs increased with the procedure of lingual orthodontics from first month (3.2%) to six (6.7%) and twelve months (7.9%). A significant increase in the plaque index (PI) and gingival index (GI) was observed from month one to twelve months. Overall mean of PI and GI was 2.07±0.809 and 1.67±0.929 respectively among the patients. <u>Conclusion:</u> The occurrence of dental plaque and gingival inflammation was mostly noticed in lingual orthodontic cases as it is difficult to remove the plaque deposits around the brackets in the lingual side. [Singh K NJIRM 2015; 6(6):74-78] **Key Words**: Dental plaque, Gingival inflammation, Lingual orthodontics, White spot lesions

Author for correspondence: Akshay Gupta, Associate professor & HOD, Department of Orthodontics, Indira Gandhi Government Dental College, Jammu,. E- mail: akshayshivali@gmail.com

Introduction: Orthodontic treatment of malocclusions & craniofacial abnormalities, improves mastication, phonation, and facial aesthetics by ensuring appropriate alignment of dentition, occlusal and jaw relationship.¹

Along with the advantages of braces, it also leads to many complications faced by the patients such as pain, food accumulation under brackets that ultimately results in gingivitis and periodontal diseases.^{2, 3}

Orthodontic treatment raises the level of plaque on teeth surfaces and microorganisms causing caries are also raised in the oral cavity which lowers the pH of the preserved plaque on the teeth surface adjacent to orthodontic appliances delaying remineralization and ultimately leads to decalcification of tooth. ⁴ Researchers have also mentioned the prevalence of white spot lesions (WSLs) among orthodontic patients ranged from 0 to 97% in their data.⁵⁻⁷

Due to increasing concerns of esthetics among young patients during treatment, the indication for lingual orthodontics nowadays is extended to the adolescents and studies have also reported reduction in the enamel decalcification with lingual appliances.⁸

In the literature, there are numerous studies showing effects of labial orthodontic treatment on oral health, but only limited research has been done considering for the same with fixed lingual orthodontic appliances.⁹⁻¹⁰This study is conducted to evaluate the changes in the oral cavity with the placement of lingual orthodontic appliances.

Material and Methods: A total of 45 patients participated in the study in a private orthodontic clinic in Jammu, India during January 2014 to May 2015. Official permission was taken and a written informed consent was obtained from the participants.

Patients who had undergone comprehensive orthodontic treatment with lingual appliance and who were lesser than 18 years of age, and had no WSL on the lingual surfaces of the front teeth were included in the study. Those who had atypical enamel formation or any restorations before the start of were excluded from the study.

Before the start of treatment, all the patients received complete oral prophylaxis treatment. The study subjects received the standard bonding protocol treatment. A supplementary layer of a dual cure single component enamel-dentin bonding agent, which contains fluoride, was applied prior to the application of maximum Cure on the upper & lower anterior teeth surfaces. This bonding agent was placed on all lingual surfaces of the anterior teeth (right canine to left canine). At every visit to the orthodontic center, all the participants were advised to maintain proper oral hygiene using an orthodontic toothbrush, an interdental brush, and dental floss.

The incidence of WSLs, plaque accumulation and gingivitis were evaluated at the interval of one, six and twelve months. The WSL index developed by Gorelick et al., (1982) was used for visual evaluation of anterior teeth, premolars, and first molars in both maxilla and mandible.¹¹

The plaque and gingival parameters were scored by Silness and Löe plaque index (Table 1), Löe and Silness gingival index (Table 2).For both indices, each tooth was probed on four sites; 3 sites on buccal surface and one on lingual surface. Buccally/ labially the surfaces were checked as mesio-buccally, disto-buccally and mid buccal surface. The scores around each tooth are totalled and divided by four to obtain index score of the tooth. Then totalling all of the scores per tooth and dividing by the number of teeth examined provides the index score per person for both indices.¹²

Scores	Criteria
0	No plaque
1	Plaque seen only by running probe along the gingival margin
2	Moderate accumulation of visible plaque
3	Abundance of plaque

Table 1: Showing Plaque index scores

Scores	Criteria				
0	Absence of inflammation				
1	Mild inflammation, slight change in color and texture				
2	Moderate inflammation and bleeding on probing				
3	Severe inflammation with spontaneous bleeding				

Table 2: Showing Gingival index scores

<u>Data analysis:</u> The SPSS version 16.0 software (SPSS, Chicago, IL, USA) was used for analysis of data. Frequency, Mean and Standard Deviation was calculated. The Student's t test and ANOVA test were used with a significance level of 5% (p < 0.05) to obtain the mean values. Pearson correlation was also used at significance level of 0.01.

Results: The average age for all patients at the start of treatment was 14.0 years (range of 11.7 - 17.1 years). Table 3 shows that mean value of White Spot Lesions (WSLs) was more among female participants where as the mean score of plaque and gingival index was higher in males. The frequency of WSLs increased with the procedure of lingual orthodontics from first month (3.2%) to six (6.7%) and twelve months (7.9%) as mentioned in Graph 1.

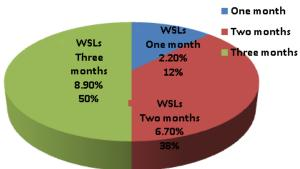

Graph 1: Showing severity of White spot lesions (WSLs)

Table 3: Mean difference in different parametersaccording to gender

	Gender	No	Mean	SD	Sig.	
WSLs	Male	25	.16	.500	.500	
	Female	20	.20	.444	.500	
Plaque index	Male	25	2.16	.850	.496	
	Female	20	1.95	.759	.490	
Gingival index	Male	25	2.00	.866	702	
	Female	20	1.25	.851	.703	

The present study showed the problems faced by study participants with lingual orthodontic appliances. A significant increase in the plaque index (PI) and gingival index (GI) was observed from month one to twelve months. Overall mean of PI and GI was 2.07 ± 0.809 and 1.67 ± 0.929 respectively among the patients (Table 4).

<u>Table 5</u> showed a positive linear correlation of Plaque index and gingival index with duration of treatment but at the same time scores of White spot lesions were not showing any significant correlation with lingual orthodontics.

NJIRM 2015; Vol. 6(6) Nov – Dec

-			uuratio			
	Duration	No	Mean	SD	f-	Sig.
					value	
	One	19	.05	.419		
WSLs	month				1.929	0.158
	Six	13	.23	.519		
	months					
	Twelve	13	.31	.506		
	months					
	Total	45	.33	.477		
	One	19	1.53	.697	11.546	0.000
Plaque	month					
index	Six	13	2.31	.630		
	months					
	Twelve	13	2.62	.650		
	months					
	Total	45	2.07	.809		
	One	19	1.16	.765		
Gingi-	month				6.383	0.004
val	Six	13	1.92	.494		
index	months					
	Twelve	13	2.15	1.144		
	months					
	Total	45	1.67	.929		
	ndard Davis					

Table 4: Mean difference in different parameters according to duration of therapy

SD: Standard Deviation

 Table 5: Showing correlation of duration of treatment

 with different parameters

	Duration	Plaque index	Gingival index	WSLs
Pearson Correlation	1	.580(**)	.465(**)	.214(*)
Sig. (2-tailed)		.000	.001	.158

** Correlation is significant at the 0.01 level (2-tailed).

Discussion: The present study showed problems like white spot lesions, accumulation of plaque, gingivitis associated with lingual appliances. The intraoral site of biomaterials has an influence on in situ biofilm formation, in lingual sites.¹⁰Effects of lingual brackets structure on clinical subgingival plaque is a major aetiological factor in the beginning, progression and recurrence of periodontal disease.¹³

In present study, it was observed that amount of plaque and gingival inflammation significantly increased with time. Similarly Lombardo et al.,

discovered a statistically significant raise in plaque index score (p < 0.05) and gingival bleeding index scores (p < 0.05) in the group of patients treated with lingual appliance.¹⁴

In other longitudinal studies, measuring pocket depth in group of patients after 6 & 12 months of time is not reliable, if the patient is not maintaining oral hygiene properly. Studies suggested that presence of fixed appliances especially on lingual side with banded molars influences the inflammation which is obviously evident with increase in gingivitis.¹⁵ Demlinga et al., mentioned in a study that insertion of fixed lingual appliances persuades an increase of plague accumulation and gingival inflammation. These changes in oral environment are mainly restricted to the bonding sites.¹⁰Sinclair et al., also mentioned about the elevation of plague accumulation in patients wearing lingual brackets.¹⁶

The findings of this study were higher as compared to other studies with fixed orthodontics on labial surfaces.^{17, 18}It could be explained by the fact that plaque deposits on the lingual gingival margins are more difficult to remove with normal oral hygiene measures as compared to labial side. Longer duration of lingual appliances causes bacterial accumulationin the gingiva and leads to gingival inflammation.¹⁹

According to many retrospective^{20,21} and prospective studies^{19,22} of the literature, wider lingual brackets cause a reduced interbracket distance and make oral hygiene procedures very difficult with consequent risk for plaque accumulation and gingivitis.²³Yun-Wah Lau et al.,²⁴ found that fixed orthodontic appliances make oral hygiene difficult and cause plaque retention even for the most motivated patients, and almost all of them experience some degree of gingival inflammation. The present findings also showed that the lingual group demonstrates more difficulty in removing food and plaque deposits around the brackets, as confirmed by the literature.^{19,22}

In the present study, the incidence of white spot lesions were less as compared to the recent data where 73-95% of WSLs were observed with fixed orthodontic appliances on labial side.^[25,26]Even the degree of severity of WSLs was less in comparison to Akin et al study showing that 35% of patients had mild WSLs, and the remaining WSLs were severely affected, either with severe WSL (25%) or with cavitation (5%).²⁷It might also be due to the application of supplementary layer of a dual cure single component enamel-dentin bonding agent, which contains fluoride. Van der Veen et al., in a randomized split-mouth trial, observed incidence of white spot lesions on labial brackets, to be five times more than on the lingual surfaces with lingual appliances.⁶

Conclusion: The incidence of plaque accumulation and gingival inflammation was comparatively more with lingual orthodontic appliances and it showed a significant increase with duration of treatment. However the occurrence of WSLs was less in case of patients with lingual appliances due to the effect of supplementary layer of a dual cure single bonding agent having fluoride in it.

References:

- 1. Fawzan AA. Reasons for seeking orthodontic treatment in Qassim region: a Pilot Study. International Dental Journal of Student's Research 2002; 1: 52-68.
- Rudzki-Janson I, Wehrbein H, Fritz U. Effects of orthodontic bands on marginal periodontal tissues. A histological study on two human species. J Orofac Orthop 2001; 62:146–56.
- 3. Gupta A, Singh K. Assessment of Oral Health Problems in Patients Receiving Orthodontic Treatment. Dentistry, an open access journal 2015; 5(2): 1-4.
- 4. Ogaard B. White spot lesions during orthodontic treatment: mechanisms and fluoride preventive aspects. Semin Orthod 2008; 3:183–193.
- Beyling F, Rainer Schwestka-Polly R, Wiechmann D. Lingual orthodontics for children and adolescents: improvement of the indirect bonding protocol. Head & Face Medicine 2013; 9(27): 2-6.
- Van der Veen MH, Attin R, Schwestka-Polly R, Wiechmann D. Caries outcomes after orthodontic treatment with fixed appliances: do lingual brackets make a difference? Eur J Oral Sci 2010; 118:298–303.
- Wiechmann D, Schwestka-Polly R, Hohoff A. Herbst appliance in lingual orthodontics. Am J Orthod Dentofacial Orthop 2008; 134:439–446.
- Hohoff A, Stamm T, Kuhne N, Wiechmann D, Haufe S, Lippold C, Ehmer U. Effects of a mechanical interdental cleaning device on oral hygiene in patients with lingual brackets. Angle Orthod 2003; 73:579–587.

- 9. Miethke RR, Brauner K. A comparison of the periodontal health of patients during treatment with the Invisalign system and with fixed lingual appliances. J Orofac Orthop 2007; 68:223–231.
- Demlinga A, Demling C, Schwestka-Pollyc R, Stieschd M, Heuere W. Short-Term Influence of Lingual Orthodontic Therapy on Microbial Parameters and Periodontal Status A Preliminary Study. Angle Orthodontist 2010; 80(3):480-484.
- 11. Gorelick L, Geiger AM, Gwinnett AJ. Incidence of white spot formation after bonding and banding. American Journal of Orthodontics 1982; 81: 93–98.
- Leo H. The gingival index, the plaque index and the retention index systems. J. Periodontal1967; 38: 610-616.
- 13. Dubey R, Jalili VP, Garg S. Oral hygiene and gingival status in orthodontics patients. J Pierre Fauchard Acad 1993; 7:43–54.
- Lombardo L, Ortan YO, Gorgun O, Panza C, Scuzzo G, Siciliani G. Changes in the oral environment after placement of lingual and labial orthodontic appliances. Lombardo et al. Progress in Orthodontics 2013; 14: 28-31.
- 15. Ahmed I, Haque SU, Nazir R. Periodontal status of first molars during orthodontic treatment. J Ayub Med Coll Abbottabad 2011; 23(1): 55-57.
- 16. Sinclair PM, Cannito MF, Goates LJ, Solomos LF, Alexander CM. Patient responses to lingual appliance. J Clin Orthod 1986; 20(6):396–404.
- Ristic M, Vlahovic Svabic M, Sasic M, Zelic O. Clinical and microbiological effects of fixed orthodontic appliances on periodontal tissues in adolescents. Orthod Craniofac Res 2007; 10:187-95.
- Eckley B, Thomas J, Crout C, Ngan P. Periodontal and microbiological status of patients undergoing orthodontic therapy. Hong Kong Dent J 2012; 9:11-20.
- 19. Stamm T, Hohoff A, Ehmer U. A subjective comparison of two lingual bracket systems. Eur J Orthod 2005; 27:420–6.
- 20. Miyawaki S, Yasuhara M, Koh Y. Discomfort caused by bonded lingual orthodontic appliances in adult patients as examined by retrospective questionnaire. Am J Orthod Dentofacial Orthop 1999; 114:83–8.
- 21. Artun JA. A post-treatment evaluation of multibonded lingual appliances in lingual orthodontics. Eur J Orthod 1987; 9:204–10.

- 22. Caniklioglu C, Ozturk Y. Patient discomfort: a comparison between lingual and labial fixed appliances. Angle Orthod 2005; 75:86–91.
- 23. Hohoff A, Fillion D, Stamm T, Goder G, Sauerland C, Ehmer U. Oral comfort, function and hygiene in patients with lingual brackets. J Orofac Orthop 2003; 64:359–71.
- 24. Yun-Wah Lau P, Wing-Kit WR. Risks and complications in orthodontic treatment. Hong Kong Dent J 2006; 3:15–22.
- 25. Tufekci E, Dixon JS, Gunsolley JC, Lindauer SJ. Prevalence of white spot lesions during orthodontic treatment with fixed appliances. Angle Orthod 2011; 2:206–210.
- Lovrov S, Hertrich K, Hirschfelder U. Enamel Demineralization during Fixed Orthodontic Treatment - Incidence and Correlation to Various Oral-hygiene Parameters. J Orofac Orthop 2007; 68:353-63.
- 27. Akin M, Tazcan M, Ileri Z, Basciftci FA. Incidence of white spot lesion during fixed orthodontic treatment. Turkish J Orthod 2013; 26:98–102.

Conflict of interest: None				
Funding: None				
Cite this Article as: Gupta A, S. Vikram, Singh K,				
Gupta A. Oral environment with lingua	al			
orthodontics. Natl J Integr Res Med 2015; 6(6):				
74-78				