Malignant fibrous Histiocytoma of Spermatic Cord: A rare case of

Paratesticular Tumor

Malignant fibrous Histiocytoma of Spermatic Cord: A rare case of Paratesticular Tumor

Manish Swarnkar¹

¹ Associate Professor, Department Of Surgery, Jawaharlal Nehru Medical College, Datta Meghe Institute Of Medical Sciences, Sawangi (Meghe), Wardha, Maharashtra, 442001

ABSTRACT

Malignant fibrous histiocytoma (MFH) is a morphologically ill-defined tumour of the soft tissues and may involve nearly every organ of the body but Malignant fibrous histiocytoma (MFH) of the spermatic cord represents an uncommon location for the most common soft-tissue tumor in adults, MFH of the spermatic cord is such a rare entity that only 33 case reports have been described reported in English-language journals to date and only one case from Indian literature. Therefore, this case report is presented in anticipation of adding numerical power to future analysis for correct treatment planning, mortality rates, and prognostic indications of a somewhat unknown subset of a common disease.

Key words: malignant fibrous histiocytoma, pleomorphic, spermatic cord, orchidectomymalignant

Corresponding author address: Manish swarnkar, associate professor, department of surgery, jawaharlal Nehru medical college, datta Meghe institute of medical sciences, sawangi (Meghe), Wardha, maharashtra, 442001 M: 9763703920,

E-Mail: mswarnkar1971@gmail.com

Conflict of interest: No

Case report is Original: YES/NO

Whether case report publishes any where? YES/NO

INTRODUCTION

Soft tissue sarcomas are rare malignant tumours that represent < 1% of malignancies.(1)Malignant fibrous Histiocytoma is the most commonly diagnosed subtype of soft tissue sarcoma, and was first reported in 1964 by O'Brien and Stout.(2) Some pathologists consider malignant fibrous Histiocytoma to be a discrete entity that may be sub classified five or six histological subtypes (pleomorphic-storiform, giant- cell, inflammatory,

Malignant fibrous Histiocytoma of Spermatic Cord: A rare case of Paratesticular Tumor

fibrous, myxoid and angiomatoid), which partially differ both clinically and prognostic ally (3, 4). The Pleomorphic subtype of MFH is regarded as the most common soft tissue sarcoma of adulthood. However, there are currently no definable criteria for its diagnosis. In fact, several recent studies have expressed considerable doubts regarding MFH, or at least its Pleomorphic type, as a distinct entity and have suggested that it represents a common morphology of a group of poorly differentiated sarcomas(5, 6) and, more rarely, other neoplasms. Malignant fibrous Histiocytoma arises mainly in the deep soft tissues of the extremities (70%) and retro peritoneum (16%) and, occasionally, in the inguinal region;4 it rarely involves the spermatic cord, and was first described at this site by Cole et al. in 1972.(7) A literature search revealed that 33 cases of spermatic cord malignant fibrous Histiocytoma have been reported in English-language journals.(8)

The rarity of spermatic cord malignant fibrous Histiocytoma has made its diagnosis, staging and treatment difficult. This report describes the clinical and histological features of spermatic cord malignant fibrous Histiocytoma, and discusses the recommended management of, and prognosis for, this tumor.

CASE REPORT

A 50-year-old male was admitted to the Department of surgery associated to Acharya Vinoba Bhave Rural Hospital Sawangi, Wardha with complaint of swelling in right inguinal region since 10 month and vague pain during walking Physical examination revealed a painless mass in the right inguinal region, of $8\times4.5 \text{cm}$ size which was fixed to the right spermatic cord. The surrounding skin was of normal appearance and no superficial inguinal lymph nodes were palpated. Physical examination was otherwise unremarkable. Blood chemistry revealed no abnormalities. Levels of tumor markers (such as carcinoembryonic antigen, α -fetoprotein and prostate specific antigen) were within normal ranges. Ultrasonography revealed a hypo echoic mass (9.5x5x4.8 cm), with a clear border, arising from the right spermatic cord. The testes and epididymides were normal.

The patient underwent right inguinal exploratory surgery. A tumor involving the spermatic cord was identified, and a frozen section was examined and considered to be malignant. Right radical Orchidectomy was subsequently performed with wide dissection of the mass. Removal of any spermatic cord remnant was performed as high as possible up to the deep inguinal ring, and the proximal extent of the cord was labeled for pathological margin evaluation. The testicle was found to be of normal size and was not involved by the tumor. The tumor was $10 \times 6 \times 4.8$ cm with an intact external surface. The cut surface of the tumor was grey-yellow and elastic . Microscopically the tumor consisted of highly Pleomorphic spindle tumor cells arranged in a storiform pattern with numerous multinucleated giant cells and frequent mitoses (mitotic count of approx 8- 10/10 hpf) along with areas of necrosis. Immunohistochemical analysis showed cd 68 positivity. Post-operative abdominal computed tomography demonstrated no retroperitoneal and mediastinal lymph-node enlargement. Surgical margins were noted to be tumor negative, and the postoperative recovery was

Malignant fibrous Histiocytoma of Spermatic Cord: A rare case of Paratesticular Tumor

uneventful. He was followed up regularly for 16 months, with no evidence of recurrence or metastasis.

Figure 1: Represents the cut section of the orchidectomy specimen which shows the fleshy tumor arising from spermatic chord and normal testis

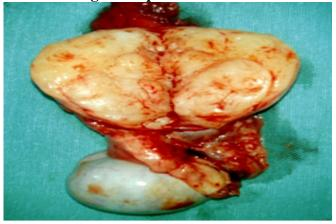

Figure 2: Low-power photomicrograph showing tumor cells with unusual morphology and severe nuclear Pleomorphism

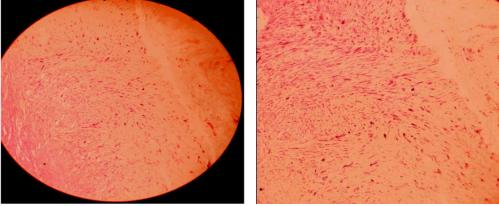

Figure 3: Represents microscopic picture of malignant fibrous Histiocytoma with the marked Pleomorphism from spindle cells to giant cells (arrow)

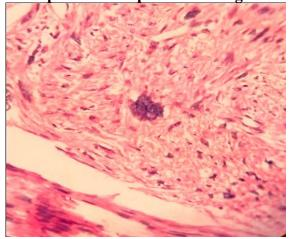

Malignant fibrous Histiocytoma of Spermatic Cord: A rare case of Paratesticular Tumor

Figure 4: Anti-CD68 immunohistochemical staining of tumour tissue. Tumour cells showed CD68 positive histocytes (arrow).



DISCUSSION

Since malignant fibrous Histiocytoma was first reported, its status as a tumor entity has been the subject of dispute and re-evaluation.(9) Malignant fibrous histiocytoma, particularly in its storiform Pleomorphic and myxoid forms, has been regarded as the most common type of soft tissue sarcoma for the last 30 years.(10) Malignant fibrous Histiocytoma arising from the spermatic cord is rare and has been reported to represent only 11% of adult spermatic cord sarcomas.(11) A literature search of the PubMed database found that 33 cases of spermatic cord malignant fibrous Histiocytoma have been reported in English literature till date (8) and only one case published in Indian literature by Sethi s et al in 2003.(12)

The pathogenesis of malignant fibrous Histiocytoma is still unknown. Tumor cells have features suggestive of fibroblastic, myofibroblastic and/or histiocytic origin, and may have developed from the fibrous tissue of the spermatic cord.(13) Histopathologically, spermatic cord malignant fibrous Histiocytoma can be divided into four morphological subtypes, depending on the predominant cellular components (in decreasing order of prevalence): storiform—Pleomorphic type (83%), giant-cell type (9%), inflammatory type (6%) and, very rarely, myxoid type.(14) MFH may mimic the histopathologic appearance of other sarcomas, e.g., de- differentiated and Pleomorphic liposarcoma, pleomorphic leiomyosarcoma.(14) MFH has no specific markers, but can show focal positivity for CD68, S100 and vimentin and is a diagnosis of exclusion.(14) The rarity of malignant fibrous Histiocytoma of the spermatic cord has led to difficulties in its diagnosis and management

DIAGNOSIS

Preoperative diagnosis of spermatic cord malignant fibrous histiocytoma is difficult, as clinical presentation and physical examination alone usually cannot determine the origin and nature of an inguinal mass. Currently, excisional biopsy and microscopic examination of tissue specimens are considered to be the gold-standard method for the diagnosis of MFH.

Case Report

Malignant fibrous Histiocytoma of Spermatic Cord: A rare case of Paratesticular Tumor

Grossly, the specimen is frequently a well-circumscribed, yellowish solid tumor. Spermatic cord MFH may infiltrate the vas deferens, pampiniform plexus and adjacent adjpose tissues (15). The epididymis and testis are characteristically not infiltrated, with the exception of neglected cases and the giant-cell subtype of MFH (15-18). Recently, a combination of fineneedle aspiration (FNA) for cytological examination and immunohistochemistry was applied to examine a patient with spermatic cord mass and surprisingly demonstrated a Pleomorphic subtype of MFH. (19) A Pleomorphic appearance and marked anaplasia as well as vimentin reactivity were found on cytological examination of these fragments, confirming the diagnosis of spermatic cord MFH of the storiform subtype. This finding, later confirmed by surgical excision and histological examination, confirmed the results obtained from FNA. The authors suggested that a FNA combined with immunohistochemical studies may replace the gold-standard open biopsy in the diagnosis of a spermatic cord MFH (19). Ultrasonography is helpful in defining neoplasms and can reveal satellite nodules. It is accurate in distinguishing testicular from non-testicular masses and eliminating other diagnostic possibilities.(20, 21) Although the imaging findings are rather nonspecific, CT and magnetic resonance imaging (MRI) studies are essential for preoperative staging and surgical planning in patients with spermatic cord malignant fibrous Histiocytoma.(22, 23) CT is necessary for staging of the pelvis and abdomen, especially when the tumor is not well differentiated.(21) MRI is an excellent modality for evaluating the extent of inguinal masses; (24) such images often show heterogeneous signal intensity on all pulse sequences, reflecting the complex histological components of the tumor.(25)

PROGNOSIS AND TREATMENT

MFH tends to recur locally thereby the treatment of choice is radical Orchidectomy, with complete removal of all seminal cord structures. Ligation of the spermatic cord should be as high as possible. Despite complete resection, local recurrence has been reported to be 51%.(14) Prognostic factors of spermatic cord malignant fibrous Histiocytoma are difficult to assess because of the relative paucity of cases and the short follow-up. Coleman et al.(11) did not identify any specific prognostic factors associated with recurrence or disease-free survival

Malignant fibrous Histiocytoma of Spermatic Cord: A rare case of Paratesticular Tumor

in adult spermatic cord sarcomas. Based on a careful review of previous reports and the present case study, we suggest that tumor biology, adequacy of surgical resection and adjuvant treatment could be the major factors that affect local control rates. Histopathological grade and size are known to be significant prognostic factors for malignant fibrous Histiocytoma, (26, 27) and the presence of satellite nodules at initial surgery increases the overall recurrence rate.

Adjuvant loco regional (ipsilateral pelvic and groin nodes and scrotum) radiation reduces the risk of local recurrence. (28) Fagundes et al., reported no local recurrence in patients receiving adjuvant radiation, compared with 37% local failure in those treated with Orchidectomy alone. (29) Modest activity with doxorubicin and dacarbazine based chemotherapy has been reported with MFH. (30, 31)

CONCLUSION

Spermatic cord MFH, a rare tumor of this location, should be considered in the differential diagnosis of scrotal, inguinal and/or spermatic cord masses. Malignant fibrous Histiocytoma presents earlier in the spermatic cord than at other sites and seems to have a more favorable prognosis. Definitive treatment is radical Orchidectomy but localized radiotherapy may decrease local recurrence rates. Satellite lesions at surgery indicate a poorer prognosis. Metastases may develop late in the lungs or mesentery, and so long-term follow-up is necessary.

CONFLICTS OF INTEREST

The authors had no conflicts of interest to declare in relation to this article.

REFERENCES

- 1. Skubitz KM, D'Adamo DR, editors. Sarcoma. Mayo Clinic Proceedings; 2007: Elsevier.
- 2. O'Brien JE, Stout AP. Malignant fibrous xanthomas. Cancer. 1964;17(11):1445-56.
- 3. Hollowood K, Fletcher C, editors. Malignant fibrous histiocytoma: morphologic pattern or pathologic entity? Seminars in diagnostic pathology; 1995.

Malignant fibrous Histiocytoma of Spermatic Cord: A rare case of

Paratesticular Tumor

- 4. Orio III PF, Dahiya R, Herman T, Thomas Jr CR, Eng TY. Malignant fibrous histiocytoma of the spermatic cord: a case report. American journal of clinical oncology. 2002;25(3):227-9.
- 5. Fletcher CD. Pleomorphic Malignant Fibrous Histiocytoma: Fact or Fiction?: A Critical Reappraisal Based on 159 Tumors Diagnosed as Pleomorphic Sarcoma. The American journal of surgical pathology. 1992;16(3):213-28.
- 6. Fletcher C. The evolving classification of soft tissue tumours: an update based on the new WHO classification. Histopathology. 2006;48(1):3-12.
- 7. Cole A, Straus F, Gill W. Malignant fibrous histiocytoma: an unusual inguinal tumor. The Journal of urology. 1972;107(6):1005-7.
- 8. Xu L, Yu Y, Li G. Malignant fibrous histiocytoma of the spermatic cord: case report and literature review. Journal of International Medical Research. 2012;40(2):816-23.
- 9. Katenkamp K, Katenkamp D. Soft Tissue Tumors: New Perspectives on Classification and Diagnosis. Deutsches Ärzteblatt International. 2009;106(39):632.
- 10. Fletcher CD, Gustafson P, Rydholm A, Willén H, Åkerman M. Clinicopathologic reevaluation of 100 malignant fibrous histiocytomas: prognostic relevance of subclassification. Journal of Clinical Oncology. 2001;19(12):3045-50.
- 11. Coleman J, Brennan MF, Alektiar K, Russo P. Adult spermatic cord sarcomas: management and results. Annals of Surgical Oncology. 2003;10(6):669-75.
- 12. Sethi S, Ashok S. Malignant fibrous histiocytoma of the spermatic cord. Journal of the Indian Medical Association. 2003;101(10):599-600.
- 13. Lin BT-Y, Harvey DA, Medeiros LJ. Malignant fibrous histiocytoma of the spermatic cord: report of two cases and review of the literature. Modern pathology. 2002;15(1):59-65.
- 14. Kallianpur A, Kapali A, Shukla N, Deo S, Muduly D, Yadav R. Intrascrotal paratesticular malignant fibrous histiocytoma-a rare case and its management. Indian journal of cancer. 2015;52(4):688.
- 15. Nistal M, Regadera J, Jareño E, Paniagua R. Inflammatory malignant fibrous histiocytoma of the spermatic cord. Urologia internationalis. 1988;43(3):188-92.
- 16. Hyouchi N, Yamada T, Takeuchi S, Machida T, Kanou H, Tanizawa A, et al. [Malignant fibrous histiocytoma of spermatic cord: a case report]. Hinyokika kiyo Acta urologica Japonica. 1996;42(6):469-71.
- 17. Staiman VR, Otoole KM, Rubin MA, Lowe FC. Giant malignant fibrous histiocytoma of the testis/spermatic cord: Psychologic and possible etilogic complications of unethical Nazi medical experimentation. Urology. 1996;48(6):939-43.
- 18. Uchida K, Oda T, Adachi H, Wakabayashi J, Hisasue S, Takagi Y. Malignant fibrous histiocytoma of the spermatic cord: a case report. International journal of urology. 1999;6(12):630-2.
- 19. Bosch-Príncep R, Martínez-González S, Álvaro-Naranjo T, Castellano-Megías VM, Salvadó-Usach MT, Martí-Mestre J. Fine Needle Aspiration and Touch Imprint Cytology of a Malignant Fibrous Histiocytoma of the Spermatic Cord. Acta cytologica. 2000;44(3):423-8.
- 20. Glazier DB, Vates TS, Cummings KB, Pickens RL. Malignant fibrous histiocytoma of the spermatic cord. The Journal of urology. 1996;155(3):955-7.

Malignant fibrous Histiocytoma of Spermatic Cord: A rare case of Paratesticular Tumor

- 21. Cardenosa G, Papanicolaou N, Fung CY, Tung GA, Yoder IC, Althausen AF, et al. Spermatic cord sarcomas: sonographic and CT features. Urologic radiology. 1990;12(1):163-7.
- 22. Kransdorf MJ, Murphey MD. Imaging of soft tissue tumors: Lippincott williams & wilkins; 2006.
- 23. Munk PL, Sallomi DF, Janzen DL, Lee MJ, Connell DG, O'Connell JX, et al. Malignant fibrous histiocytoma of soft tissue imaging with emphasis on MRI. Journal of computer assisted tomography. 1998;22(5):819-26.
- 24. Johnson III RF, Chaljub G, Johnson Jr RF, Singh H, Orihuela E. MRI of malignant fibrous histiocytoma of the spermatic cord. Journal of computer assisted tomography. 2000;24(4):620-1.
- 25. Park S-W, Kim H-J, Lee J, Ko Y-H. Malignant fibrous histiocytoma of the head and neck: CT and MR imaging findings. American Journal of Neuroradiology. 2009;30(1):71-6.
- 26. Pezzi CM, Rawlings MS, Esgro JJ, Pollock RE, Romsdahl MM. Prognostic factors in 227 patients with malignant fibrous histiocytoma. Cancer. 1992;69(8):2098-103.
- 27. Le Doussal V, Coindre JM, Leroux A, Hacene K, Terrier P, Bonichon F, et al. Prognostic factors for patients with localized primary malignant fibrous histiocytoma: a multicenter study of 216 patients with multivariate analysis. Cancer. 1996;77(9):1823-30.
- 28. Khoubehi B, Mishra V, Ali M, Motiwala H, Karim O. Adult paratesticular tumours. BJU international. 2002;90(7):707-15.
- 29. Fagundes H, Lai P, Dehner L, Perez C, Garcia D, Emami B, et al. Postoperative radiotherapy for malignant fibrous histiocytoma. International Journal of Radiation Oncology* Biology* Physics. 1992;23(3):615-9.
- 30. Patel SR, Plager C, Papadopoulos NE, Benjamin RS. Myxoid malignant fibrous histiocytoma: experience with chemotherapy. American journal of clinical oncology. 1995;18(6):528-31.
- 31. Padula GD, Schmitz M. Adult paratesticular malignant fibrous histiocytoma treated with surgery, systemic chemotherapy and postoperative adjuvant radiotherapy. Journal of cancer research and therapeutics. 2006;2(4):201.