## Oral Verruca Vulgaris: Report Of Two Rare Cases And Review

Dr. Manjiri Joshi\*, Dr. Arpan Shah\*\*, Dr. Shivlal Vishnoi\*\*\*

\*Reader, Department of Oral Medicine and Radiology, \*\* Senior lecturer, Dept. of Oral and maxillofacial pathology, \*\*\* Department of Periodontics, Manubhai Patel Dental College & Hospital, Vadodara, Gujarat (India)

**Abstract**: Varieties of verrucous and papillary lesions affect skin as well as oral mucosa. These are either benign or reactive. Verruca vulgaris is one of the most commonly observed skin growths, widely known as "wart" and a lesion of childhood. Intraoral warts can occur at any age but are most commonly seen in age group of 30-50 years with equal incidence in both genders. It is found commonly on the palate followed by lip, tongue, buccal mucosa and rarely seen on gingiva. Conservative surgical excision with safe margins is the treatment of choice. Two rare case reports of Verruca vulgaris present on very rare intra oral site, gingiva have been discussed in this article. Key message: Papillary and verrucous lesions are not uncommon in oral cavity but reported cases of oral Verruca vulgaris are very rare. Gingiva is again a very rare site for oral warts. [Joshi M et al NJIRM 2013; 4(4): 145-148]

**Key Words:** Verruca vulgaris, Gingiva, Benign, Reactive, Wart.

**Author for correspondence:** Dr. Manjiri Joshi, Reader, Department of Oral Medicine and Radiology, Manubhai Patel Dental College & Hospital, Vadodara, Gujarat (India) e-mail: maitri.joshi2@gmail.com

Introduction: Papillary and verruciform epithelial proliferations are fairly common in oral and paraoral region, representing at least 3% of biopsied oral lesions. They may be single or multiple, with pedunculated or sessile base or diffusely involve broad areas of the oral mucosa. Various intraoral exophytic growths include squamous papilloma, focal epithelial hyperplasia, condyloma accuminatum (genital warts), verruca vulgaris (common wart), verrucous leukoplakia, verruciform xanthoma, verrucous carcinoma etc <sup>1</sup>. Wart is the result of inoculation of human papilloma virus (HPV) and has long been recognized with various clinical expressions<sup>2</sup>. The viral inclusion is commonly found in the nuclei of vacuolated cells present in the granular layer and stratum malpighii <sup>3</sup>. The virus causes a benign epithelial hyperplasia giving the lesion a hard, hyperkeratinized appearance, because of which the lesion is often called verrucae vulgaris. Intraoral warts can occur at any age but are most commonly seen in age group of 30-50 years with equal incidence in both genders<sup>4</sup>. Reported prevalence of oral warts in immunocompetent hosts is <0.5% <sup>5</sup>. Usually the lesion is asymptomatic, but may cause cosmetic problems if they are present on lips <sup>6</sup>. Infectivity rate of oral wart is extremely low and are seen most commonly on the palate followed by lip, tongue, buccal mucosa and rarely on the gingiva. It has acroform, acro-papilloform and cryptiform surface producing conspicuous hyperkeratosis, elevated with discrete borders <sup>7, 8</sup>. Here we discuss

two such rare case reports of oral warts on very rare oral site, gingiva.

**Case 1**: A-26-year-old male reported to the outpatient department of oral medicine with complaint of discoloration of teeth. Intra oral examination revealed solitary sessile growth, present on palatal gingiva of size 4x3 mm in relation to #24 and #25 giving finger like projections and keratotic surface

**Figure 1**: Intra oral exophytic Verrucous growth on

palatal gingiva

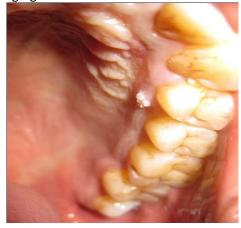

**Case 2:** A 55-year-old male reported to the outpatient department of oral medicine with complaint of replacement of his missing teeth. Intra oral examination revealed multiple small papillary sessile, painless keratotic growths present on palatal gingiva in relation to tooth #27

Figure 2: Intra oral small multiple papillary/Verrucous growths present on palatal gingiva

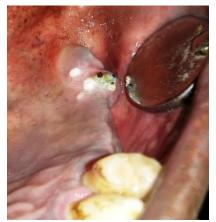

In both the cases there was neither tenderness nor bleeding on palpation of the lesion. No similar lesions were noted elsewhere in body. Both the cases were exposed to surgical excision under proper aseptic precautions & local anesthesia. Excised specimen was sent for histopathological revealed examination, which hyper orthokeratinized stratified squamous epithelium thrown into small papillary projections supported by thin connective tissue cores. The epithelium was acanthotic with long rete pegs, and covered by thick layer of keratin, suggestive of Verruca **Vulgaris** 

**Figure 3**: Photomicrograph showing features of Verruca vulgaris [magnification of 100X with H& E stain]

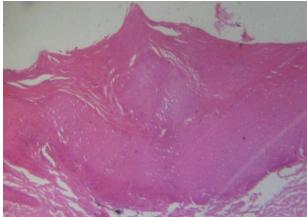

**Discussion:** Verruca vulgaris, also known as the common wart, has been estimated to occur in 10% of children and young adults, with the range of

greatest incidence between the ages of 12-16 years <sup>9</sup>. Different forms of wart makes the differential diagnosis complex. Its association with human papilloma virus (HPV) has been well documented <sup>10</sup>. Human papilloma viruses are double-stranded DNA viruses that can induce hyperplasic, papillomatous and verrucous squamous cell lesions in the skin and various mucosal sites <sup>11</sup>.

The first description of common wart dates back 25 AD when Celsus described the clinical features of the plantar, genital and common skin wart. In 1907, Ciuffo reported the infectious nature of warts <sup>12</sup>. These are benign, elevated, firm nodules with characteristic papillomatous surface projections. The most common site of occurrence is fingers. Oral lesions are relatively rare and usually caused by auto inoculation from lesions on the fingers and hands <sup>4</sup>. Both cases were devoid of any skin lesions.

The term "Gingival wart" was first coined by Tomes in 1848 and described it as a localized, benign HPV induced epithelial hyperplasia on gingiva <sup>1</sup>. Intra oral warts can occur at any age with preponderance in age group of 30-50 years and equal incidence in both genders. Its association with HPV has raised questions about its association with oral squamous cell carcinoma <sup>11, 12</sup>. The virus lives within the epithelium of the lesion and can be seen microscopically as intra nuclear viral inclusions and specially altered clear cells with small, pyknotic nuclei (koilocytes). The resulting growth in most of the cases eventually disappears after a year or two even if left untreated. Hence exact role of the virus in the etiopathogenesis of these lesions is yet unclear.

Differential diagnosis of oral warts as discussed earlier includes squamous papilloma, condyloma acuminatum, focal epithelial hyperplasia, exophytic squamous cell carcinoma, keratocanthoma, exophytic verrucous carcinoma and verruciform xanthoma<sup>13</sup> which share similar clinical impression but can only be differentiated on the basis of histopathological examination.

Conservative surgical excision with safe margins is the treatment of choice. Frequently similar lesions if left untreated may resolve spontaneously and those that persist should be removed surgically either by routine excision or laser ablation. Intralesional injections should be used as a last resort 14, 15. In both the cases conservative surgical excision with safe margins was performed. There are many treatment options for cutaneous warts, with topical salicylic acid therapy identified as the most effective by the Cochrane review <sup>16</sup>. Their report suggested that there is no other safe and effective therapy in regard to higher cure rates and fewer adverse effects. Other therapies include cryotherapy, imiquod, bleomycin, intralesional immunotherapy, pulsed dye laser therapy<sup>11</sup> and alternative & complementary medicine.

Conclusion: Dental professional routinely come across many intra oral soft tissue growths that appear almost in 4% of patients, and are never biopsied. Such oral mucosal masses with irregular or nodular surface alterations are of special concern. With lack of knowledge all may appear to be papilloma, but there are several diverse malignancies, contagious infections, sexually transmitted diseases, vascular and reparative lesions, and viral proliferations associated with a wide range of different types of human papilloma virus. Therefore clinical impression for particular lesion is of paramount importance and dental professional may be the first person to diagnose those abnormalities.

**Key message:** Common "wart", also known as Verruca vulgaris, is the lesions affecting skin. Intra oral warts, although rare, are diagnostic challenge for dental professional and must be differentiated from other similar lesions.

**Acknowledgement:** We sincerely acknowledge Dr. Rajendrasinh Rathod, Chairman Manubhai Patel Dental College for his co-operation.

## **References:**

 Bond TE. Bond's book of oral disease. Squamous papilloma, fourth edition [Internet]. United states, 1999 [cited 2011 April 28].

- Available from http://www.maxillofacialcenter.com/BondBook/mucosa/papilloma.html
- 2. Handa S, Kumar B. Oral verrucae: a case report. Indian Journal of Dermatology 1994;39(3):56-7.
- 3. Deshingkar S A, Barpande S R. Gingival Wart: An Uncommon Lesion International Journal of Oral & Maxillofacial Pathology 2011;2(4):59-62.
- 4. Neville BW, Damm DD, Allen CM, Bonquot JE. Editors. Oral and Maxillofacial Pathology. 3rd ed. New Delhi: Reed Elsevier India Pvt. Ltd.;2009.362p.
- 5. Bouquot JE. Common oral lesions found during a mass screening examination. J Am Dent Assoc 1986;112:50-7.
- 6. King MD, Reznik DA, Christine MD, Mark D, Larsen NM, Osterholt D, et al. Human Papilloma Virus associated oral warts among Human Immunodeficiency Virus seropositive patients in the era of highly active anti-retroviral therapy: an emerging infection. Clin Infect Dis 2002;34:641-8.
- 7. Sivapathasundharam B Shifa S. Oral verruca vulgaris: report of a rare case. Ind J Dent Res 2004;15:32-34.
- 8. Scully C, Cox FM, Prime SS, Maitland NJ. Papillomavirus: the current issues in relation to oral disease. Oral Surg Oral Med Oral Pathol 1988;65:526-32.
- 9. Plasencia JM. Cutaneous warts: diagnosis and treatment. Prim Care 2000;27:423-34.
- 10. Irene H. Kim, Muralidhar Mupparapu. Oral Verrucous Vulgaris- A Review of the Current Literature and Evidence-Based Therapies. J Orofac Sci 2010; 2(1):pgno.
- 11. G. Fabbrocini, S. Cacciapuoti and G. Monfrecola. Human Papillomavirus Infection in Child. The Open Dermatology Journal 2009;3:111-116.
- 12. Green TL, Eversole LR, Leider AS. Oral labial verruca vulgaris: Clinical, histologic and immunohistochemical evaluation. Oral Surg Oral Med Oral Pathol 1986;62:410-16.
- 13. Joshi R, Ovhal A. Verruciform xanthoma: report of five cases. Indian J Dermatol 2012; 57(6):479-82.
- Regezzi JA, Sciubba J. Oral Pathology: Clinial-Pathologic Correlations. 2nd ed. Philadelphia: WB Saunders 1993:178-80.

- 15. Chen YK, Hsue SS, Lin LM, Lin CC, Terezhalmy GT, Riley CK, Moore WS. Oral verruca vulgaris. Quintessence Int 2002;33(2):162-3.
- 16. Gibbs S, Harvey I, Sterling JC, Stark R. Local treatments for cutaneous warts. Cochrane Database Syst Rev 2004;(4):CD001781.

Conflict of interest: None

Funding: None