Imaging In Oral Cancers – A Practical Approach

Dr Jigna V Raja *, Dr.Vidya Priyadharshini**, Dr.Aruna.G***

*Assistant Professor, Department of Oral Medicine and Radiology, Dr Syamala Reddy Dental College Hospital and Research Centre, Bangalore, ** Reader, ***Assitant professor, Department of Periodontology, JSS Dental College and Hospital, Mysore, India

Abstract: Imaging techniques have become an important element in the field of oral oncology. Continued research has led to technical progress in the existing modalities and addition of newer, exiting and highly accurate techniques. Although this is a boon, it has created differences of opinion regarding the ideal choice of imaging techniques. Inappropriate choice of imaging modality can result in delay in diagnosis and treatment thereby inducing more suffering for the patients. This problem is more so with imaging of oral cancers and responsible decisions of oral clinicians and radiologists is of paramount importance. In developing nations, problem is compounded by various other factors like affordability, availability and awareness. Thus, an imaging protocol needs to be devised that helps a clinician choose the best imaging modality for a particular clinical situation. This review illustrates the imaging protocol in the form of a decision tree, describes the various imaging techniques, their utility in evaluation of oral cancers and practical problems associated with these techniques. [R Jigna NJIRM 2016; 7(1):112-119]

Key Words: Oral Oncology, Imaging modality, Ideal choice, Developing countries, Decision tree.

Author for correspondence: Dr. Aruna. G, JSS Dental College and Hospital, Mysore, India.

E-mail: arunaperio@yahoo.co.in

Introduction: Oral cavity malignancies have been a significant cause of mortality and morbidity among the human population particularly in developing countries. India has one of the highest incidence of Oral cancer in the world and burden approximates 20-30% of all cancers.^{1,2} Oral cancer ranks number one among men and number three among women in India.³ Treatment related morbidity is particularly high which include problems in speech, swallowing, chewing and cosmetic deformities. After the treatment of a oral cavity cancer the patient can experience a tumor recurrence, rate varying from 18 to 76%^{4,5} and the prognosis continue to be poor with only 50% five year survival rate.

Despite continued research and advances in the field of oral oncology, the survival rates have not improved significantly in decades. This is because of the two main reasons. Firstly, the oral cancer lesions are detected only at an advanced stage when they have invaded the deeper structures and metastasized to another location. most likely the lymph nodes of the neck.⁶ Secondly, there could be an inappropriate assessment of the lesion in terms of depth and extent, bone invasion, status of lymph node involvement and distant metastasis, thereby leading to inappropriate treatment planning and therapy failure.^{7,8} Hence it is important not only to detect the tumors at the earliest but also make an adequate assessment which is critical for appropriate planning of surgical, radiation and chemotherapy treatment.

The three most important tools for detection and appropriate assessment of oral malignancies are the clinical evaluation, assessment with imaging modalities and histopathological analysis. The clinical evaluation and digital examination needs mastery of skills, and is inferior from the point of view of consistent accuracy and objectivity, more so in inaccessible intra oral sites. Accurate lymph node assessment and appropriate staging are also difficult with clinical examination alone.^{9,10,11} Histopathological examination by biopsy is a useful method to confirm diagnosis and to estimate the malignant potential of tumor. However for accurate grading of malignancy, sampling of tumor tissue from advancing front of cancer would be necessary; this requires access to the site of the tumor, skill of the surgeon, adequate sampling of the tumor tissue and expertise of the pathologist.^{12,13} Hence Assessment with imaging remains the most practical approach for evaluation and adequate assessment of oral malignancies. Advances in the field of imaging have proved to be a boon in this regard. The important applications of imaging in oral cancers include:

Screening for oral cancer: Imaging can be used to determine if a person has any suspicious areas or abnormalities that might be cancerous. Screening for cancer is usually recommended for people who are at increased risk (due to their family history, lifestyle, or age).

Diagnosis/staging: Imaging can give important information regarding location, extent, depth, proximity to anatomical structures and lymph node assessment. Used in this way, imaging can help determine what stage of the cancer and determining the treatment modality.

Guiding cancer treatments: Imaging can be used to make cancer treatments less invasive by narrowly focusing treatments on the tumors thereby minimizing the damage to the adjacent normal tissues. Imaging can also assess if the tumor has been eliminated without any residual tumor tissue remaining.

Determining of a treatment response: Imaging can be used to assess if a tumor is shrinking or if the tumor has changed and is using less of the body's resources than before treatment.

Monitoring for cancer recurrence: Advanced imaging modalities have been useful in accurately differentiate between post chemo-radiation sequelae and tumor recurrences.

Number of imaging modalities are available which are used to evaluate the oral cavity cancers including

Conventional radiography (Panoramic radiography, Intraoral radiography) Nuclear medicine Scintigraphy Ultrasonograhy (US) Computed Tomography (CT) Magnetic Resonance Imaging (MRI) Positron Emission Tomography (PET) Single Positron Emission Computed Tomography (SPECT) Positron Emission Tomography/ Computed Tomography

(PET/CT)

Screening with conventional **Radiography:** Conventional imaging techniques with x-rays are most familiar type perhaps the of imaging. Orthopantomography (OPG) provides a good overall view of the jaws and the dentition.¹⁴ A combination of OPG and intraoral radiography play an important role in the detection of bone invasion especially in determining the supero-inferior extent in carcinoma of the mandibular gingiva. This assessment of the superoinferior extent is one of the most important factors influencing surgeons in choosing between a rim or segmental resection of the mandible. A study comparing OPG combined with intraoral radiography and CT in detecting the supero-inferior extent of tumor invasion of mandible, concluded that there was no difference in the diagnostic accuracy between the two techniques.¹⁵ Brown et al compared the various imaging modalities like OPG, Scintigraphy, CT and MRI in the management of oral squamous cell carcinomas. OPG showed highest specificity (93%) when compared with other modalities (CT-88%, MRI-86%). However, the sensitivity of OPG was

lower than CT, MRI. Hence, it was suggested that decision to resect the mandible as a part of the management of oral cancer should be taken on the evidence of clinical examination, periosteal stripping and at least two imaging techniques that compliment each other in terms of specificity and sensitivity. A combination of OPG and Scintigraphy has high specificity and sensitivity thereby giving accurate results.¹⁶ These simple techniques also have added advantages like economical, easy availability, familiarity to the clinician, easy and most practical approach in the screening of oral cancers.

However, conventional radiographs cannot show small erosion of the inner cortex and give no information on the medullary bone; It cannot detect the bone changes unless there is 30-50 percent of bone loss.^{17,18} Although an experienced radiologist can get a sense for the approximate three-dimensional location of a tumor from a radiograph, in general, a plain radiograph is twodimensional and hence important information such as the depth of the carcinoma cannot be assessed. There are also technical limitations for the use of OPGs particularly when there are large or ulcerative tumors.¹⁹

Bone Scintigraphy: Bone imaging with radionuclides is a non-invasive technique for demonstrating the osteoblastic lesion of the skeletal system. It is based on the uptake of a radiotracer that occurs where bone is being formed or repaired. It can be particularly helpful in tumors of head and neck which invade the adjacent bones. A bone loss upto 5 percent can also be detected with accuracy with a bone scan. Such bone invasion occurs more often in tumors of the buccal mucosa and gingiva.²⁰ It is also of particular importance in distant metastasis in the bones. It is economical and has high sensitivity. However, this technique suffers from a lack of specificity. The metabolic changes may occur in several benign dental conditions like healing extraction wounds, dental abscesses, periodontal abscesses, pericoronitis and osteomyelitis and hence produce positive bone scintigrams.²¹

CT Scans: In the neoplasm of head and neck, CT is better able to determine the extent of neoplasm than clinical examination and can reveal lymph nodes that are not clinically apparent. For these reasons CT has become an essential part of the workup of patients who have oral neoplasms. Neoplasms are detected on CT based on their density and morphology. It delineates the bone architecture and hence the extent of bone involvement by the lesion. Measurement of the volume of oral tumor by three dimensional spiral CT are reliable and are of the greatest benefit to the clinicians in pre and postoperative assessment.²² Perfusion CT is a new imaging technique that has been only recently introduced to the field of head and neck cancer. It assesses tumor vascularity and appears promising in detection of both primary and recurrent cancer.^{23,24} CT– guided biopsy has also gained acceptance because of its safety and high accuracy.²⁵ CT scan is also currently used for radiation therapy planning, with a specific positioning and immobilizing device. It will play an essential role, along with MRI, in the development of conformal radiation therapy.²⁶

However, there are disadvantages with the use of CT. Presence of amalgam fillings and metallic prosthesis in the oral cavity can result in artifacts and obscures the anatomy and pathology in the sections where devices are included. A CT scan is not as useful in cases where soft tissue malignancies are required to be studied. Hence a CT is not recommended in cases of carcinomas of tongue and gingiva, instead MRI is preferred.

MRI: In head and neck cancers, MRI scan is particularly helpful in soft tissue tumors for its exact extent, localization, tissue differentiation and shows the involvement of the adjacent structures. MRI can assess the presence of marrow edema and hence bone infiltration which cannot be appreciated with CT. The T1 images can delineate the outlines of the lesions and T2 images better assess the composition of lesion whether it is fluid, fat, water or muscle.^{27,28} Fat suppression (FS) MRI improve the detection and delineation of head and neck lesions, because of the abundance of fat and the complex anatomy of the head and neck.²⁹ Contrastenhanced FS T1-weighted images offer complementary information on the precise characterization of complex tumors such as vascularization, tumor necrosis, perineural tumor spread and meningeal infiltration. FS T2-weighted images offer better contrast between tumors and adjacent muscle, fat and mucosa as compared with contrast-enhanced FS T1-weighted images.^{30.31} Hence by using more than one combination of sequences, important details of the extent and composition of the lesions can be determined.

MRI can better assess the occult metastasis as the lymph nodes give the same signal intensity as the primary tumor.³² In cases of salivary gland tumors, MRI can better assess the fine details of the gland

architecture. It is particularly helpful in detecting deep tissue extension, marrow infiltration/edema, perineural spread and the parotid portion of facial nerve using high-resolution techniques.³³ New MRI techniques are increasingly being researched for use in head and neck malignancies and soon may become part of routine assessment. These include Dynamic contrast-enhanced gradient echo MR imaging, Volumetric interpolated breath-hold examination (VIBE)- sequence MRI, Diffusion weighted imaging MRI sequence and Iron oxide enhanced MRI.³⁴

However there are potential technical limitations such as artifacts due to swallowing, blood circulation and presence of metallic restorations and bridges in the oral cavity. Claustrophobia and the impossibility to remain supine in obstructed airway patients account for a few percentages of technical failure. Another disadvantage of MRI is it good on the bone. That means tumors with more of bone involvement are not delineated well as with the CT. The main hindrance to the use of this modality is the cost factor and availability. This forces the clinician to make an inferior choice which results in errors in accurate assessment thereby compounding the problem.

Ultrasonography: Ultrasound uses sound waves with frequencies above those humans can hear. A transducer sends sound waves traveling into the body which are reflected back from organs and tissues, allowing a picture to be made of the internal organs. In head and neck malignancies it is mainly limited to the tumors in salivary glands and detection of lymph nodes metastasis. For lesions in the parotid, submandibular and sublingual glands, ultrasound is an ideal tool for initial assessment. These are relatively superficial structures accessible by high resolution ultrasound, which provides excellent resolution and tissue characterization without a radiation hazard.³³ The main advantages are low cost and easily accessible technique and can easily guide a fine-needle aspiration.³⁵ However, this technique has several drawbacks: it does not explore the deep structures, it is operator dependent, and it does not provide standardized reference images for the clinicians.

SPECT/CT: SPECT/CT is a imaging technique that combines the functional information from Scintigraphy with the anatomical information from Computed Tomography into one set of images. It measures the concentration of chemicals injected into the body, and

provides images of the chemical function of body parts of interest. In this technique the image obtained by a gamma camera is a 2-D view of 3-D distribution of a radionuclide. SPECT/CT scans, however, are significantly less expensive than PET/CT scans, in part because they are able to use longer-lived more easily-obtained radioisotopes than PET/CT. However, Goerres et al in 2005 concluded that PET/CT is superior to SPECT/CT in assessment of oral carcinomas.³⁶

PET/CT: PET/CT is a physiological imaging for assessment of metabolism within the tissues. It is basically the fusion of the two techniques of PET and CT. CT helps in localization of the tumor and PET helps in characterization.³⁷ Therefore both together as PET/CT gives the anatomical as well as the physiological information regarding a tumor. The main application of PET/CT is in the assessment of patients with cancer using the glucose analogue 2-[18] fluoro- 2-deoxy-Dglucose (FDG). Cancer cells have increased glucose utilization and FDG PET/CT is used to investigate the increased FDG metabolism of malignant cells compared with non-malignant cells. The FDG uptake is evaluated with quantification procedure called as Standard Uptake Value (SUV). FDG PET/CT plays an increasing central role in the detection and management of head and neck cancers because most of the cancers in this region are squamous cell carcinomas. This technique is particularly useful in assessment of occult primary tumors and lymph nodes which are missed in other radiographic techniques. It helps in accurate staging of the carcinomas also assess the post treatment results and responses. The residual tumor and recurrences are also better assessed by this technique. PET/CT better assess the operability upto 95%. This technique is highly sensitive. The specificity is compromised and there are false positive results when there are other infections present. For ex: post chemotherapy, the patients immunity is low and prone for infections. This can result in false uptake of the radiotracer and false positive results.^{38,39} It cannot be used in cases of uncontrolled diabetes where the blood sugar levels are higher than 150mg/dl. The high cost can make it unaffordable to large groups of the population. Cost factor is especially important in developing nations like India where the per capita income of an average individual is about \$ 275 whereas the cost the imaging modalities like PET/CT is over \$500.

Significance of assessing bone invasion: Adequate assessment of tumor is critical for appropriate

treatment planning. Treatment for early stage tumors typically involves radiation and chemotherapy or surgery stage advanced whereas. disease requires combination therapy of surgery, radiation and/or chemotherapy.⁶ Early bone invasion by a tumor is of paramount importance when treatment is considered, which has a great impact on survival rate. Conservative surgical approach such as marginal resection is carried out in case of superficial bone involvement, 40,41,42 whereas segmental resection is the treatment of choice in case of bone marrow invasion.⁴³ Inability to detect invasion of the tumor in the bone i.e underassessment may lead to inadequate resection resulting in local recurrences and potential regional or distant metastasis, poor prognosis and reducing the survival rates. On the other hand, overassessment of bone invasion, leads to high rate of futile radical surgical procedures resulting in high morbidity and esthetic and reconstructive difficulties (figure 1). Hence, making an appropriate choice among the various alternatives of imaging modality for adequate assessment of bone invasion by the oral malignancies is of utmost importance and requires the clinicians' discretion and practical approach.

Decision tree in imaging of oral cancers: (figure 2)

The imaging of the oral cancers involves evaluation of primary neoplasm as well as searching the neck metastasis to the lymph nodes. When assessing the primary tumors, an imaging protocol in the form of a 'decision tree' can be followed so that bone invasion can be adequately assessed and prompt treatment can be initiated.

Kalavrezos et al compared the clinical features of oral carcinomas with histologically determined bone infiltration in 60 patients. The study showed that the tumors located at the retromolar area all showed histologic invasion of the tumor in the bone (100%). Tumors of the alveolar process showed bone invasion in 71% cases. In, 52% cases of SCC of the floor of the mouth osseous infiltration was evident. Among the 5 patients with carcinomas of tongue, 2 patients showed bone involvement among 3 patients with carcinoma in buccal mucosa, 1 showed bone invasion. Depending on the data, the tumors of retromolar area and alveolar ridge were considered to be high risk group for bone invasion while tumors of floor of mouth, tongue and the buccal mucosa formed the low risk group for bone invasion.⁷ Thus the site of the tumor plays a role in the choice of the imaging modality.

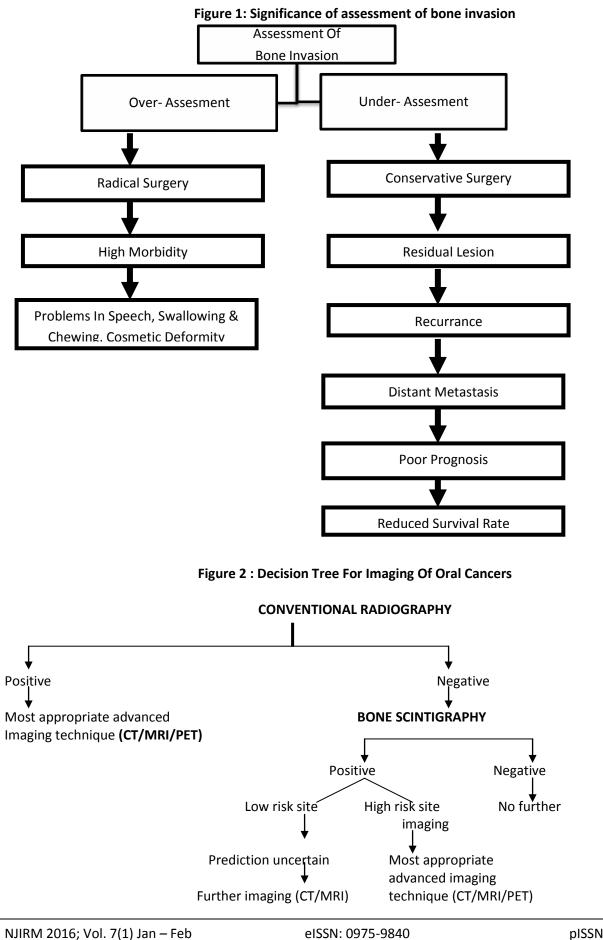

Nakayama et al assessed the diagnostic accuracy of panaromic radiography, panaromic radiography combined with intraoral radiography and CT in detecting the bone invasion by gingival carcinoma. They concluded that Panaromic radiography and Intraoral radiographs should be adopted as the initial imaging modality to determine the extent of superior inferior invasion of the bone in cases of carcinoma.¹⁵ A positive finding of bone invasion justifies the need for further sophisticated imaging techniques such as the CT, MRI or PET/CT depending on the clinical situation. However, a negative finding on OPG+IR does not rule out the possibility of bone invasion by the tumor. Hence further investigations may be required depending on the clinicians' discretion.

A nuclear imaging Scintigrapgy is highly sensitive technique to assess the bone involvement and occult metastasis in the skeleton.^{44,45} Bone involvement can be predicted with 98% sensitivity in this technique. However, since the technique suffers from lack of specificity chance for false positives is high and hence careful assessment of results is necessary. In such cases the site of tumor helps in assessment. If the tumor is located in high risk areas, the bone involvement by the tumor is almost always present. In tumors localized in low risk areas, the prediction is uncertain and hence further diagnostic tests are recommended. For patients with negative bone scanning, the risk of osseous infiltration is low.

Choice among further sophisticated imaging modalities depend on number of factors like availability, affordability and clinical situation. If clinical findings are suggestive of bone involvement, the preferred imaging method is CT as it assesses bone architecture better. If the clinical findings are suggestive more of soft tissue involvement and nodal metastasis, MRI is the preferred imaging modality.

In addition to these, several new techniques that aid in diagnosis and staging of oral carcinomas like SPECT and PET/CT are also available. PET/CT is superior and is of particular value in investigation of occult primary tumors, staging primary disease, detection of residual and recurrent lesions.³⁸ Though these techniques have proved their utility in oral cancer assessment, its use is limited because of high cost and limited availability.

Nodal metastasis can be accurately assessed with Ultrasonography, CT, MRI or newer technologies like $\mathsf{PET}^{^{46,47,48}}$

In cases of salivary gland tumors ultrasonography is inexpensive and invaluable tool particularly in subperficially placed tumors within parotid, submandibular glands. When deeper portion of the gland is involved, an MRI or CT is mandatory to evaluate the complete tumor extent, local invasion and perineural spread. For all tumors detected in the sublingual gland and minor salivary gland, an MRI should be performed as the risk of malignancy is high.³⁴ The role of nuclear medicine and PET scan, in imaging of parotid masses has not yet been established.⁴⁹

Conclusion: Imaging in oral cancer is a crucial investigations and an appropriate decision of the clinician is critical in terms of mortality and morbidity. With multiple choices available, it can be difficult to make the apposite judgment. In such situations, following a simple imaging protocol can fetch better results. In developing country like India, additional factors like cost and availability of imaging modalities have a bearing on the decisions taken by the clinicians. Following the imaging protocol will lessen the burden on both the patient and health care system as unnecessary procedures can be circumvented.

References:

- 1. Hamada G.S Bos AJ, Kasuga H, Hirayama T: Comparative epiemiology of oral cancer in Brazil & India.Tokai J Exp. Clin. Med 1991;16(1)63-72.
- 2. Kuruvilla J. Utilizing dental colleges for the eradication of oral cancer in India. Indian J Dent Res 2008;19(4): 349-353.
- Sankaranarayanan R.: Oral caner in India: An epidemiologic and clinical review. Oral Sirg. Oral Med. Oral Path 1990;69:325-330.
- 4. Carvalho AL, Magrin J, Kowalski LP. Sites of recurrence in oral and oropharyngeal cancers according to the treatment approach. Oral Diseases 2003; 9:112–118.
- 5. Alkureishi LWT, de Bree R, Ross GL. RADPLAT: an alternative to surgery? Oncologist 2006;11:469–80.
- 6. Rumboldt Z, Day TA, Michel M. Imaging of oral cavity cancer. Oral Oncology 2006;42:854–865.
- Kalavrezos ND, Gratz KW, Saller HF, Stahel WA. Correlation of imaging and clinical features in the assessment of mandibular invasion of oral carcinomas. Int J Oral Maxillofac Surg 1996;25:439-445.

- Van Cann EM, Rijpkema M, Heerschap A, van der Bilt A, Koole R, Stoelinga PJW. Quantitative dynamic contrast-enhances MRI for the assessment of mandibular invasion by squammous cell carcinoma. Oral Oncol 2008;44:1147-1154.
- Atula TS, Varpula MJ, Kurki TJ, Klemi PJ, Grenman R. Assessment of cervical lymph node status in head and neck cancer patients: palpation, computed tomography and low field magnetic resonance imaging compared with ultrasound-guided fineneedle aspiration cytology. Eur J Radiol 1997;25:152–61.
- 10. Alderson DJ, Jones TM, White SJ, Roland NJ. Observer error in the assessment of nodal disease in head and neck cancer. Head Neck 2001;23:739–43.
- 11. Haberal I, Celik H, Gocmen H, Akmansu H, Yoruk M, Ozeri C. Which is important in the evaluation of metastatic lymph nodes in head and neck cancer: palpation, ultrasonography, or computed tomography? Otolaryngol Head Neck Surg 2004;130:197–201.
- 12. Woolgar JA. Histopathological prognosticators in oral and oropharyngeal squamous cell carcinoma. Oral Oncology 2006;42:229-239.
- 13. Woolgar JA, Triantafyllou A. Pitfalls and procedures in the histopathological diagnosis of oral and oropharyngeal squamous cell carcinoma and a review of the role of pathology in prognosis. Oral Oncology 2009;45(4-5):361-385.
- 14. Shaha AR. Preoperative evaluation of the mandible in patients with carcinoma of the floor of mouth. Head Neck 1991;13(5):398–402.
- 15. Nakayama E, Yoshiura K, Yuasa K, Tabata O, Araki K, Kanda S, et al.Detection if bone invasion by gingival carcinoma of the mandible: A comparison of intraoral and panaromic radiography and computed tomography. DMFR 1999;28:351-356.
- Brown JS, Lewis-Jones H. Evidence for imaging the mandible in the management of oral squamous cell carcinoma: a review. Brit J Oral Maxillofac Surg 2001;39:411–418.
- Edelstyn GA, Gillespie PJ, Grebbell FS. The radiological demonstration of osseous metastases. Experimental observations.Clin Radiol 1967;18:158– 62.
- O'Brien CJ, Carter RL, Soo KC, Barr LC, Hamlyn PJ, Shaw HJ. Invasion of the mandible by squamous cell carcinomas of the oral cavity and oropharynx. Head Neck Surg 1986;8:247–56.

- Weber A, Kaneda T, Scrivani S, Aziz S. Cysts, tumors, and nontumorous lesions of the jaws. In: Som P, Curtin H, editors. Head and neck imaging. St. Louis, MO: Mosby; 2003:930–94.
- 20. MacComb WS, Fletcher GH.: Cancer of the Head and Neck. Baltimore, Williams and Wilkins 1976.
- 21. Front D, Hardoff R, Eliezer R. Bone scintigraphy in primary tumors of the head and neck. Cancer 1978;42:111-117.
- 22. Cavalcanti CM, Vannier MW. Measurement of the volume of oral tumors by three-dimensional spiral computed tomography. DMFR 2000;29:35-40.
- Gandhi D, Hoeffner EG, Carlos RC, Case I, Mukherji SK. Computed tomography perfusion of squamous cell carcinoma of the upper aerodigestive tract. Initial results. J Comput Assist Tomogr 2003;27(5):687–93.
- 24. Rumboldt Z, Al-Okaili R, Deveikis J. Perfusion CT for head and neck tumors: pilot study. Am J Neuroradiol 2005;26(5): 1178–85.
- 25. Gatenby RA, Mulhern CB, Strawitz J. CT-Guided Percutaneous Biopsies of Head and Neck Masses. Radiology 1983;146: 717-719.
- 26. Yan J, Lu J, Li BS, Li WH, Hou DL, Liu J. [CT and MRI image fusion in three-dimensional conformal radiotherapy for cranial carcinoma]. Zhonghua zhong liu za zhi [Chinese journal of oncology]. 2007 Dec;29(12):935-7.
- Yasumoto M, Shibuya H, Takeda M, Korenaga T. Squamous cell carcinoma of the oral cavity: MR findings and value of T1-versus T2-weighted fast spin-echo images. Am J Roentgenol 1995;164(4):981–7.
- Smoker W. The oral cavity. In: Som P, Curtin H, editors. Head and Neck Imaging. St. Louis, MO: Mosby; 2003. p. 1377–464.
- 29. Tien RD, Hesselink JR, Chu PK, J Szumowski. Improved detection and delineation of head and neck lesions with fat suppression spin-echo MR imaging. AJNR 1991;12:19–24.
- Dubin MD, Teresi LM, Bradley Jr WG, JE Jordan, PJ Pema, SK Goergen et al. Conspicuity of tumors of the head and neck on fat-suppressed MR images: T2-weighted fastspin- echo versus contrastenhanced T1-weighted conventional spinecho sequences. Am J Roentgenol 1995;164:1213–1221.
- Su CY, Lui CC. Perineural invasion of the trigeminal nerve in patients with nasopharyngeal carcinoma: imaging and clinical correlations. Cancer 1996;78:2063–2069.

- 32. Schneider A, Forstner R. The Value of MRI in Imaging Malignant Head and Neck Tumours. Imaging Decisions MRI 2007;11(2):3-10.
- Lee YYP, Wong KT, King AD, Ahuja AT. Imaging of salivary gland tumours. European Journal of Radiology 2008;66:419–436.
- 34. Simon LL, Rubinstein D. Imaging of oral cancer. Otolaryngol Clin N Am 2006;39:307-317.
- 35. Righi PD, Kopecky KK, Caldemeyer KS, Ball VA, Weisberger EC, Radpour S. Comparison of ultrasound-fine needle aspiration and computed tomography in patients undergoing elective neck dissection. Head Neck 1997;19(7):604–10.
- Goerres GW, Schmid DT, Schuknecht B, Eyrich GK. Bone Invasion in Patients with Oral Cavity Cancer: Comparison of Conventional CT with PET/CT and SPECT. Radiology 2005; 237:281–287.
- 37. Feliu AL. The role of chemistry in positron emission tomography. J Chem Educ 1998:55–60.
- Babin E, Desmonts C, Hamon M, Benateau H, Hitier, M. PET/CT for assessing mandibular invasion by intraoral squamous cell carcinomas. Clin Otolaryngol 2008;33:47-51.
- Wong WL, Batty V. Role of PET/CT in maxillo-facial surgery. Brit J Oral Maxillofac Surgery 2009;47:259-67.
- Fly MB, Moore C. Marginal resection of the mandible in the management of squamous cancer of the floor of the mouth. Am J Surg 1974;128:490-3.
- 41. Bartfelbort SW, Bahn SI, Ariyan S. Rim mandibulectomy for cancer of the oral cavity. Am J Surg 1987;154:423-8.
- 42. Poop, El MA. The marginal mandibulectomy for the treatment of mandibular tumors. Br J Oral Maxillofac Surg 1989;27:132-8.
- 43. Soderholm AL, Lindqvist C, Sankila R, Pukkala E, Teppo L. Evaluation of various treatments for carcinoma of the mandibular region. Br J Oral Maxillofac Surg 1991;29:223-9.
- 44. Merick MV. Bone scintigraphy an update. Clin Radiol 1989: 40: 231-2.
- 45. Fischer-Brandies E, Seifert C. Bone scintigraphy: an aid in deciding on the extent of bone resection in malignant oral tumors. J Oral Maxillofac Surg 1995: 53: 768-70.
- 46. Vassallo P, Wernecke K, Roos N, Peters PE. Differentiation of benign from malignant superficial lymphadenopathy: the role of high-resolution US. Radiology 1992;183:215-20.

- 47. Vassallo P, Edel G, Roos N, Naguib A, Peters PE. Invitro highresolution ultrasonography of benign and malignant lymph nodes: a sonographic-pathologic correlation. Invest Radiol 1993;28:698-705.
- 48. van den Brekel MW, Castelijns JA, Stel HV, Golding RP, Meyer CJ, Snow GB. Modern imaging techniques and ultrasoundguided aspiration cytology for the assessment of neck node metastases: a prospective comparative study. Eur Arch Otorhinolaryngol 1993;250:11-7.
- 49. Alvi A, Myers EN, Carrau RL. Malignant tumors of the salivary glands. In: Myers EN, Suen JY, editors. Cancer of the head and neck. 3rd ed. Philadelphia, PA: WB Saunders Co.; 1996. p. 525-61.

Conflict of interest: None

Funding: None

Cite this Article as: Raja J, Priyadharshini V, Aruna. G. Imaging In Oral Cancers – A Practical Approach. Natl J Integr Res Med 2016; 7(1): 112-119